Leiomyoma or Collagenoma?



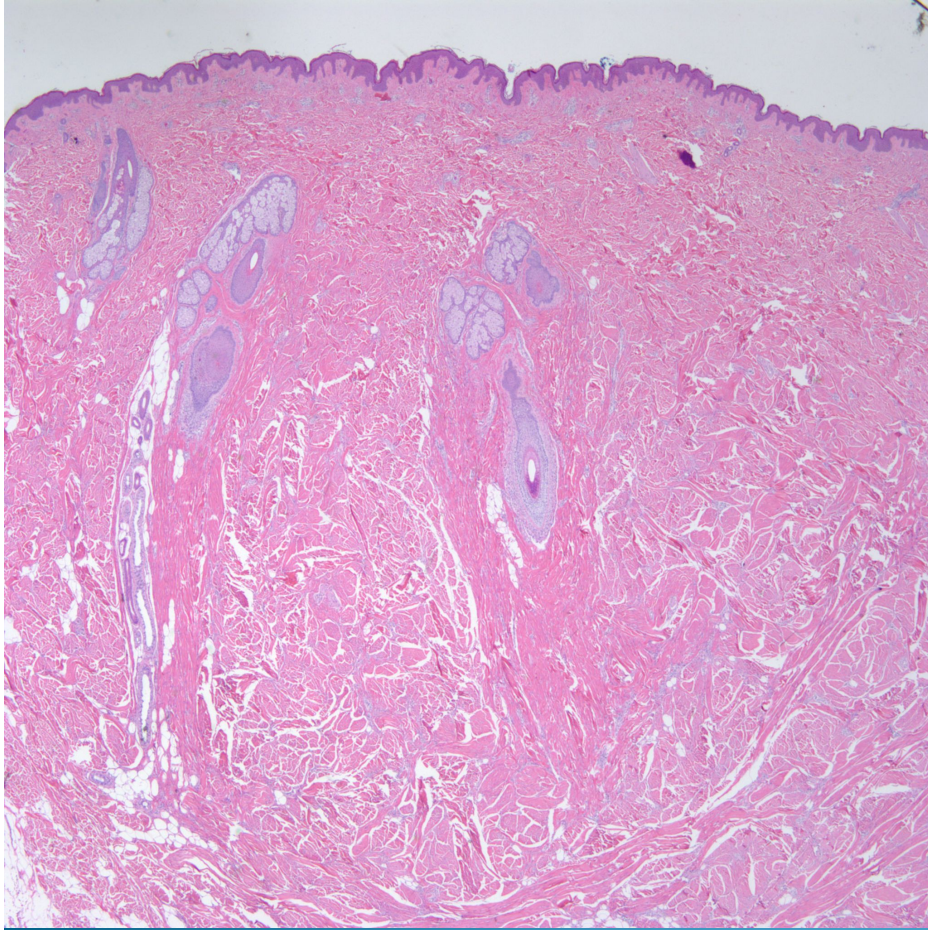

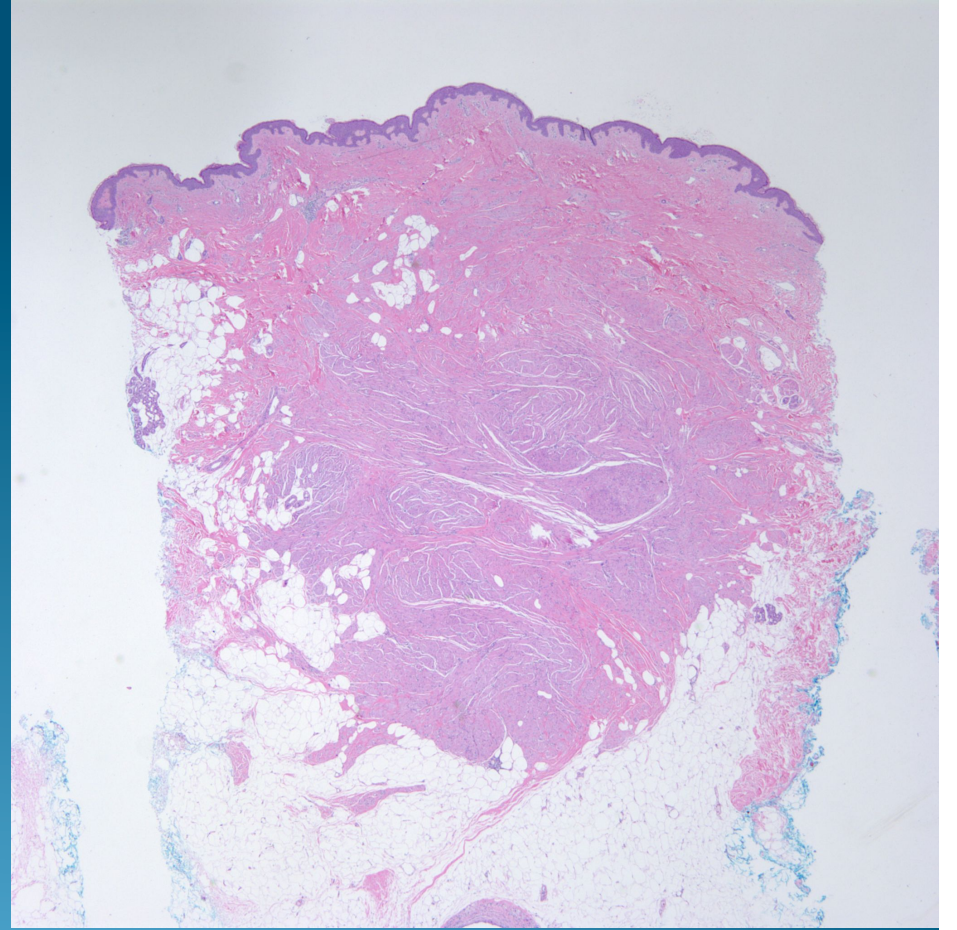

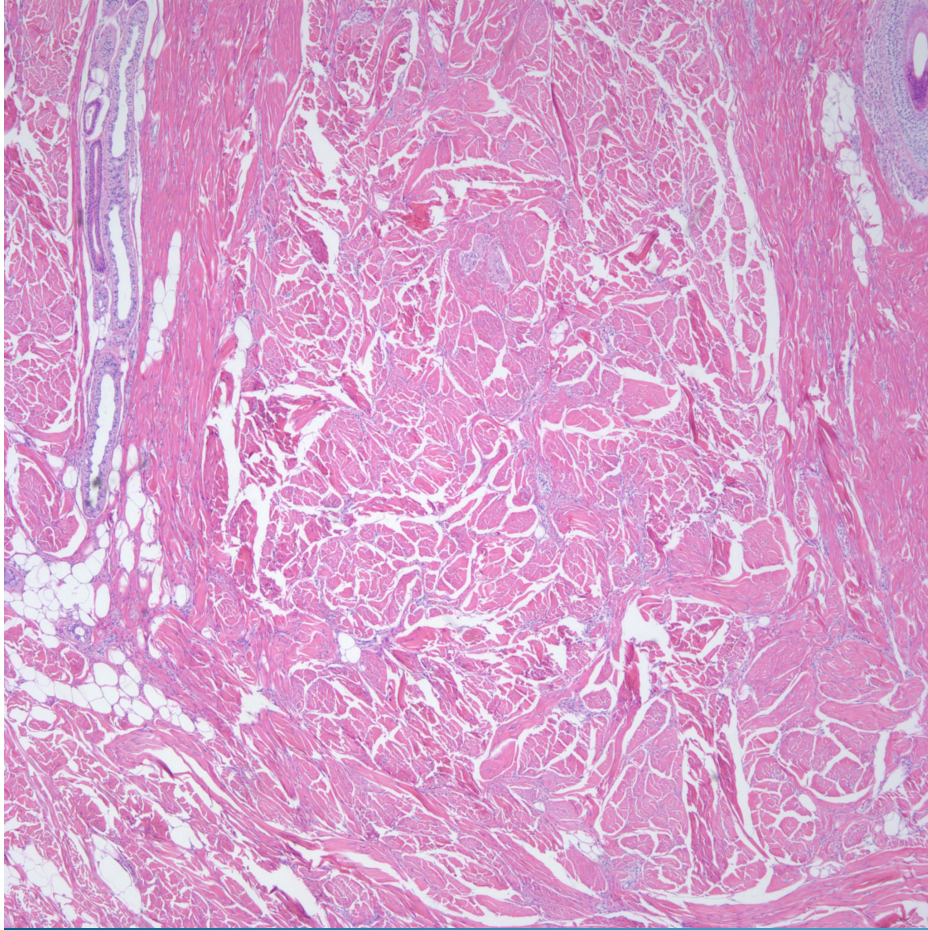

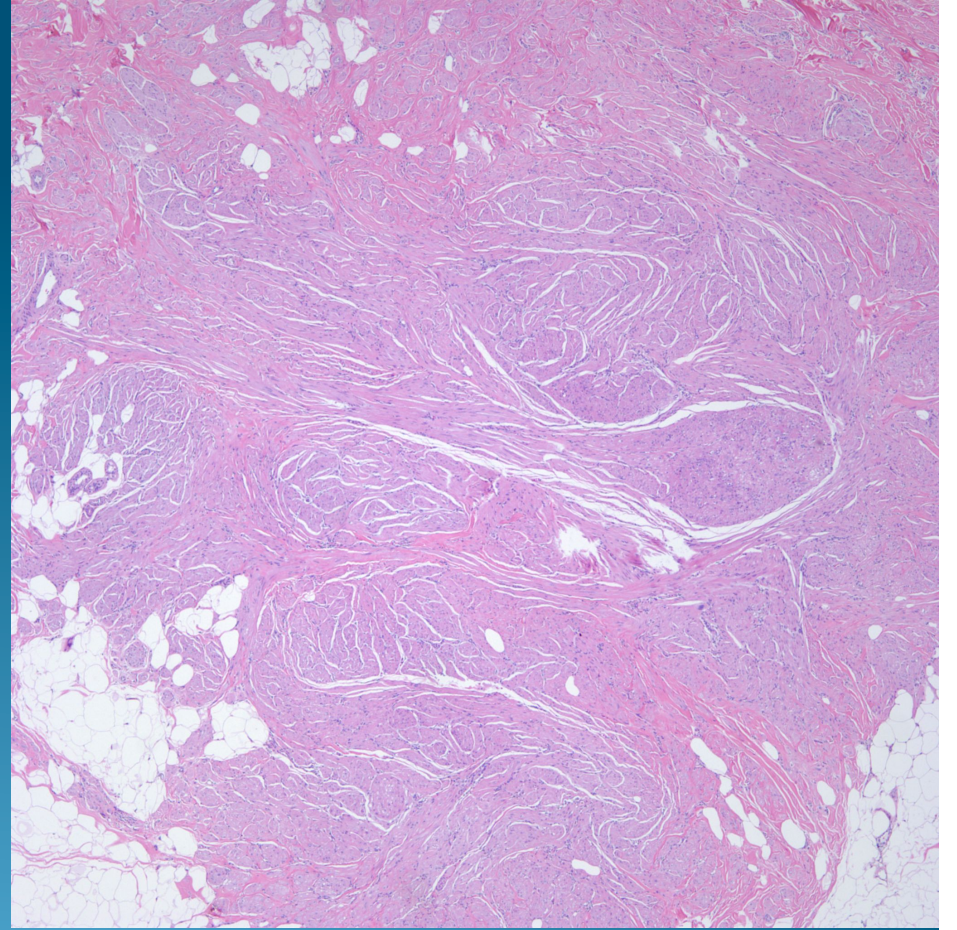

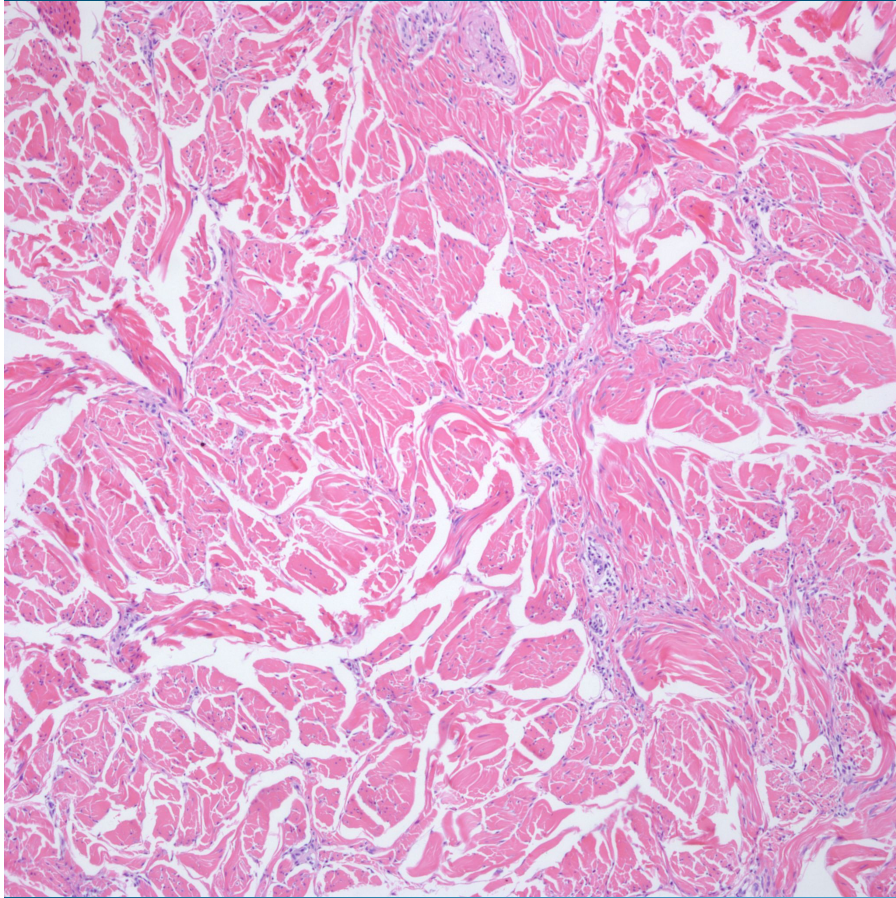

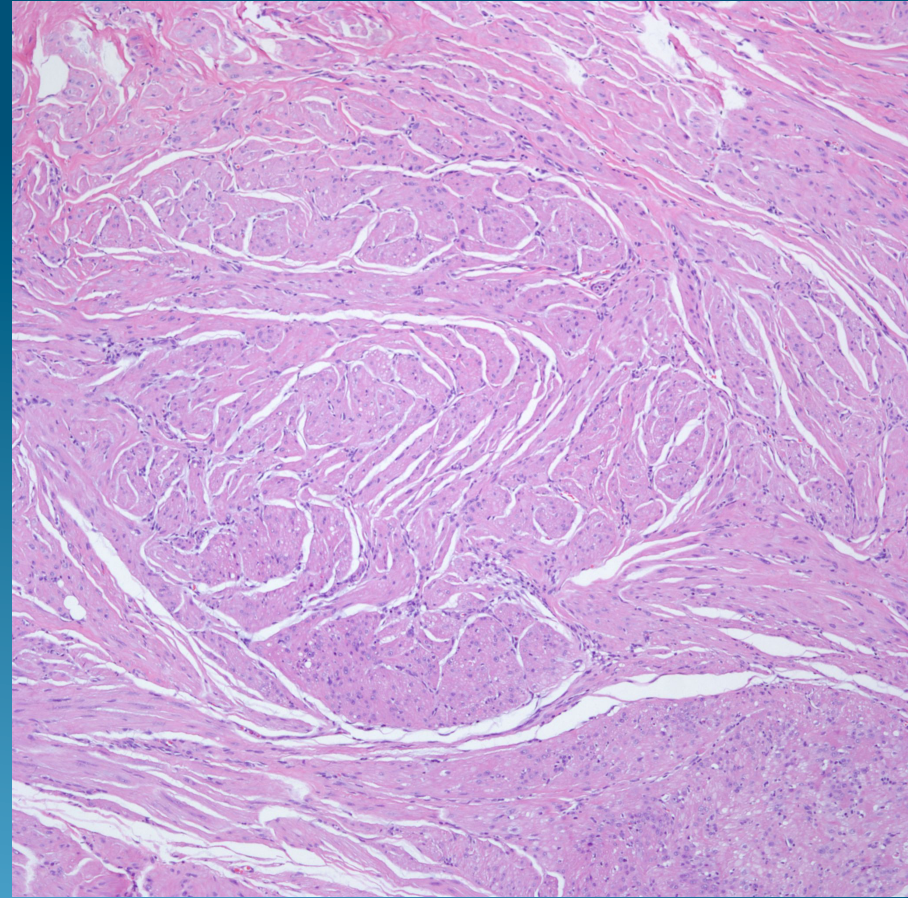

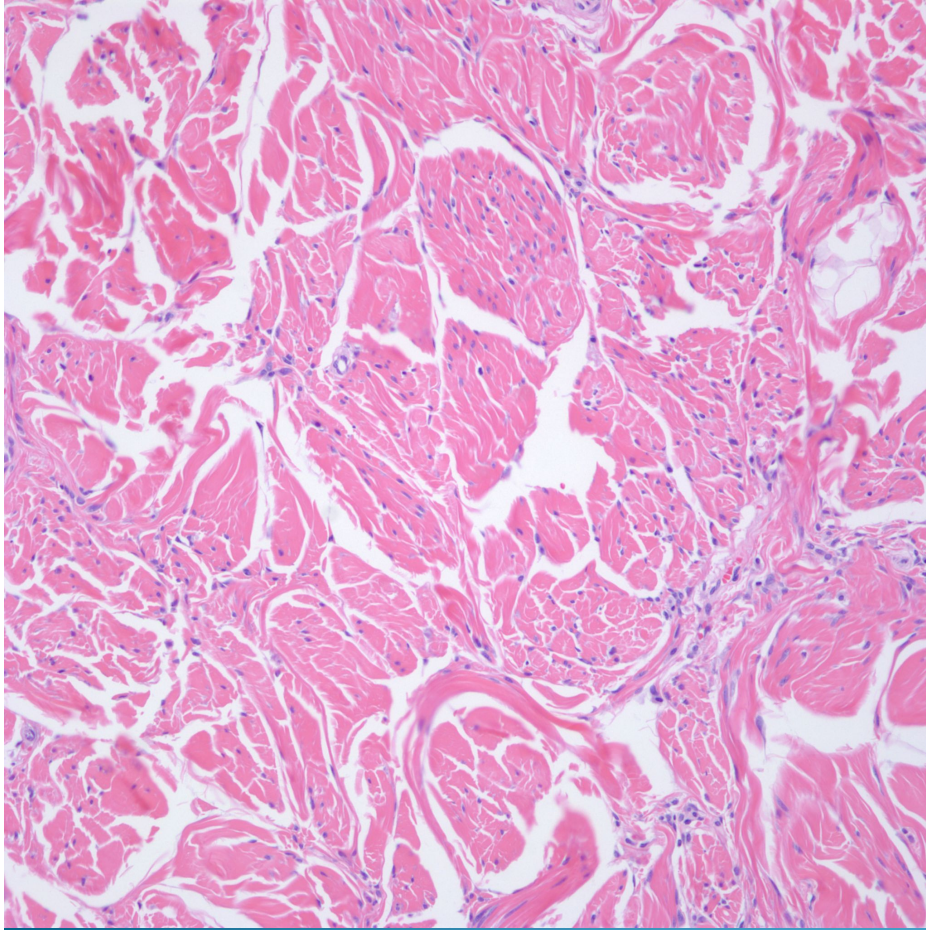

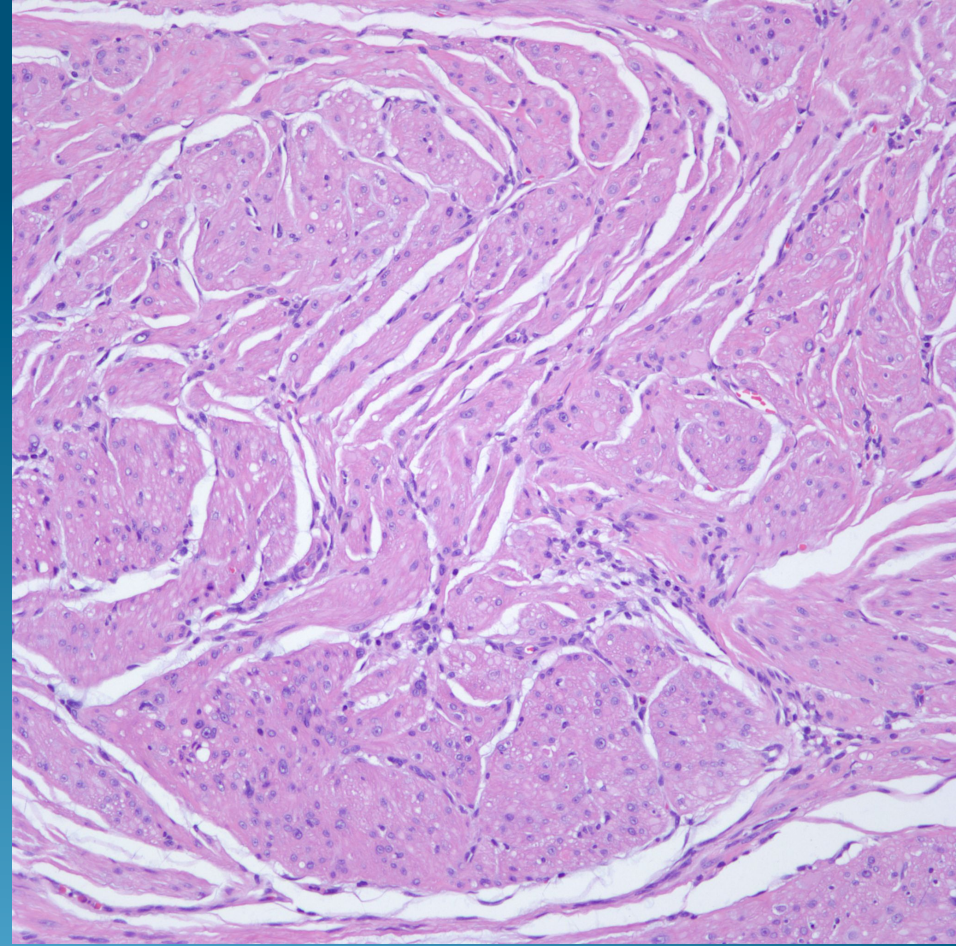

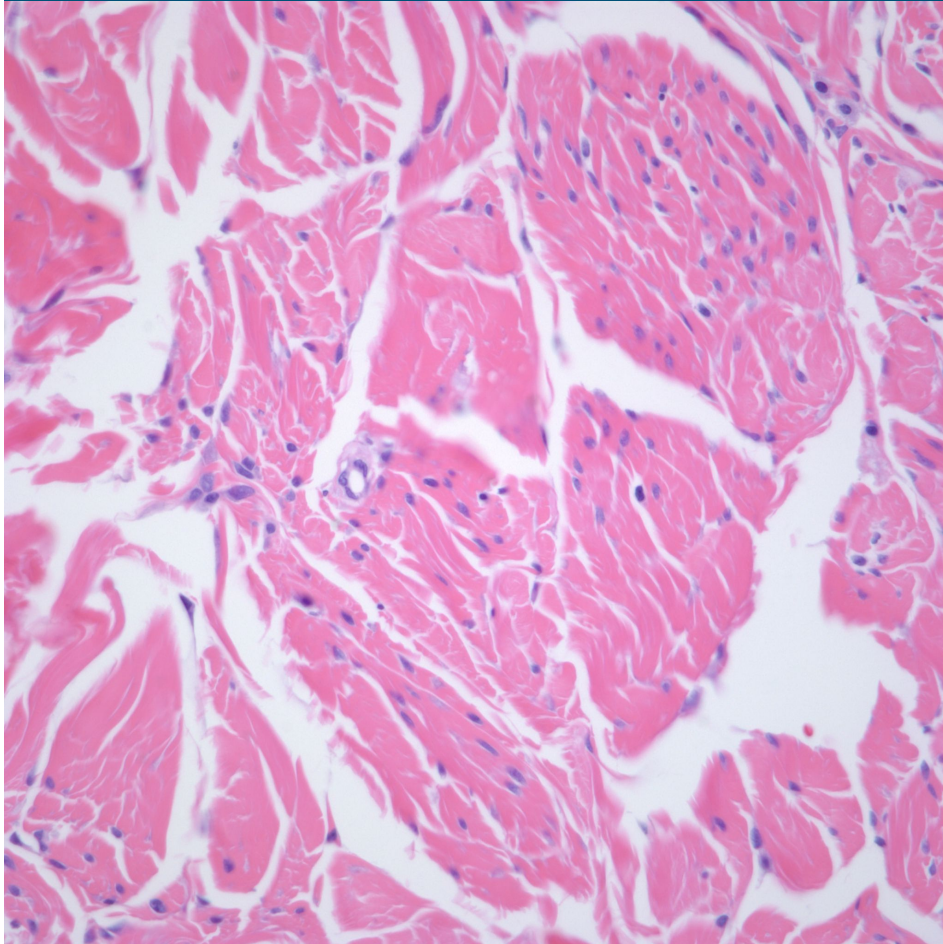

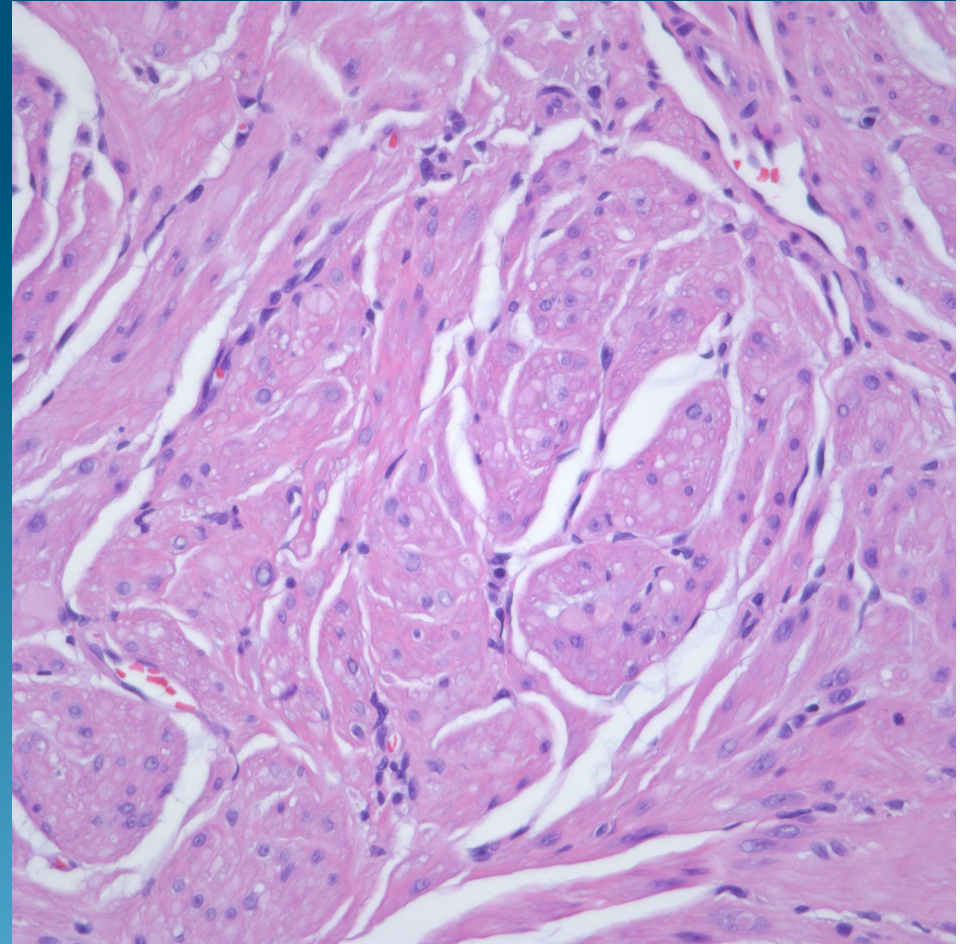

Leiomyoma or Collagenoma?



Collagenoma (Connective Tissue Nevus)

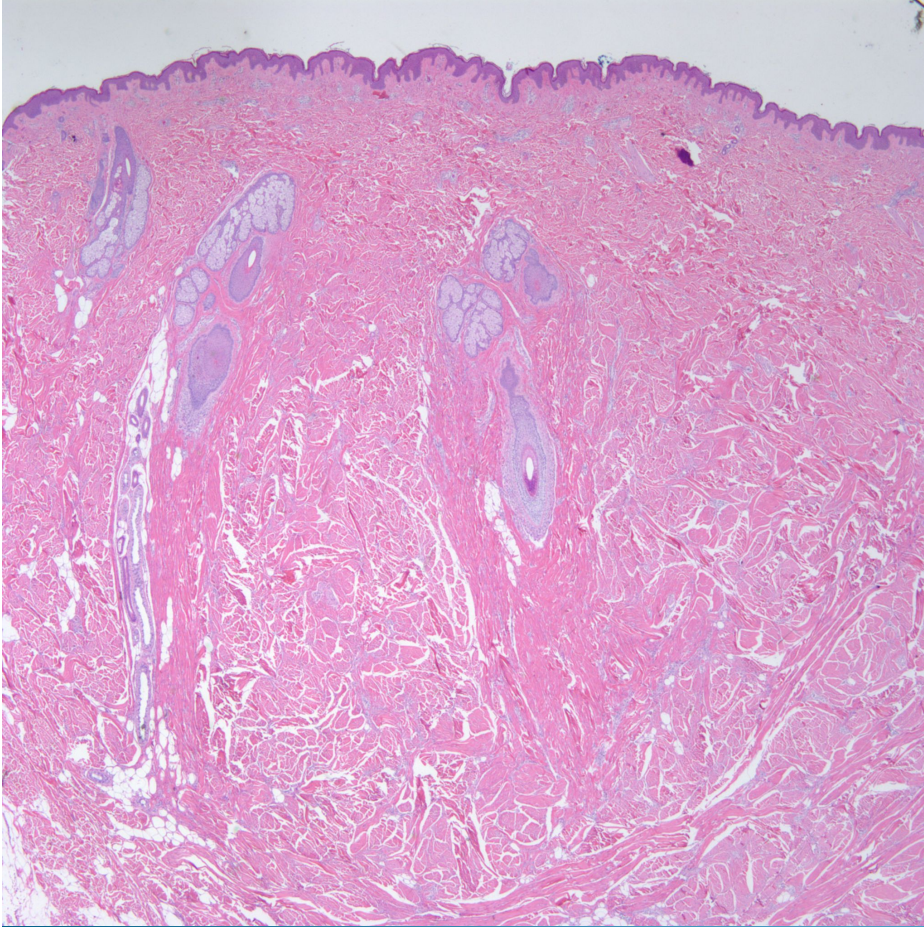

Cutaneous Leiomyoma

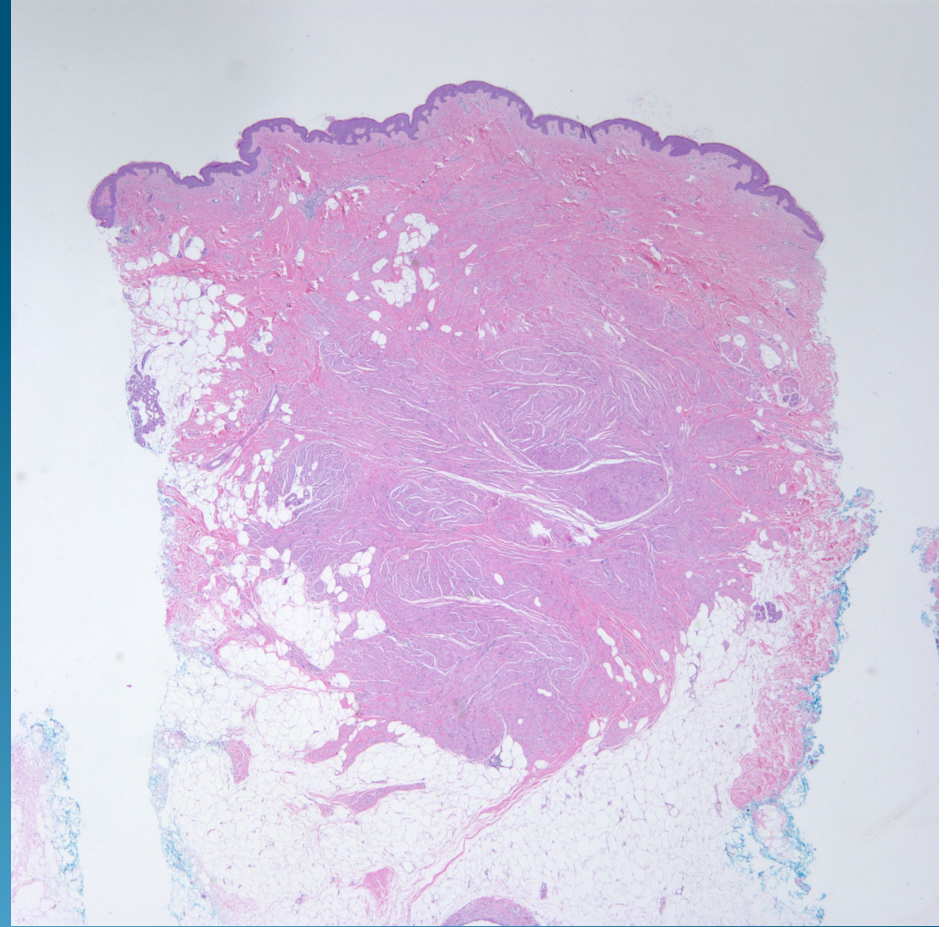

Abundant eosinophilic staining cytoplasm



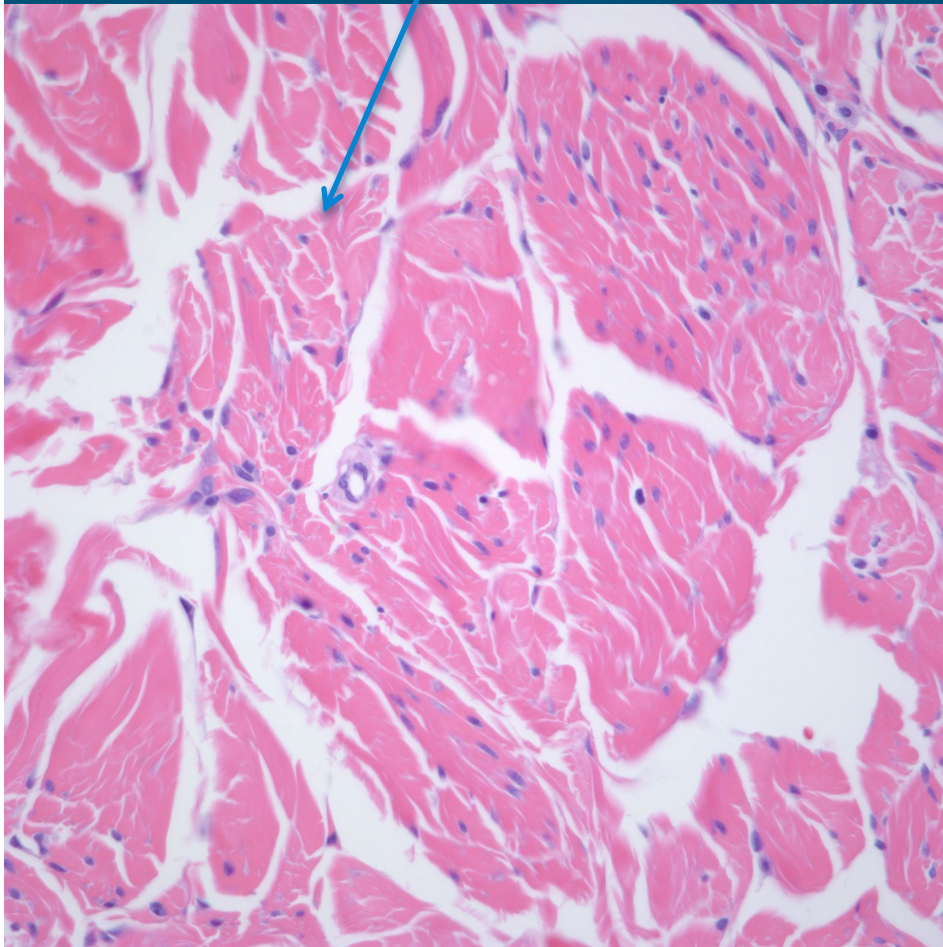

Round to oval nuclei with intersecting fascicles



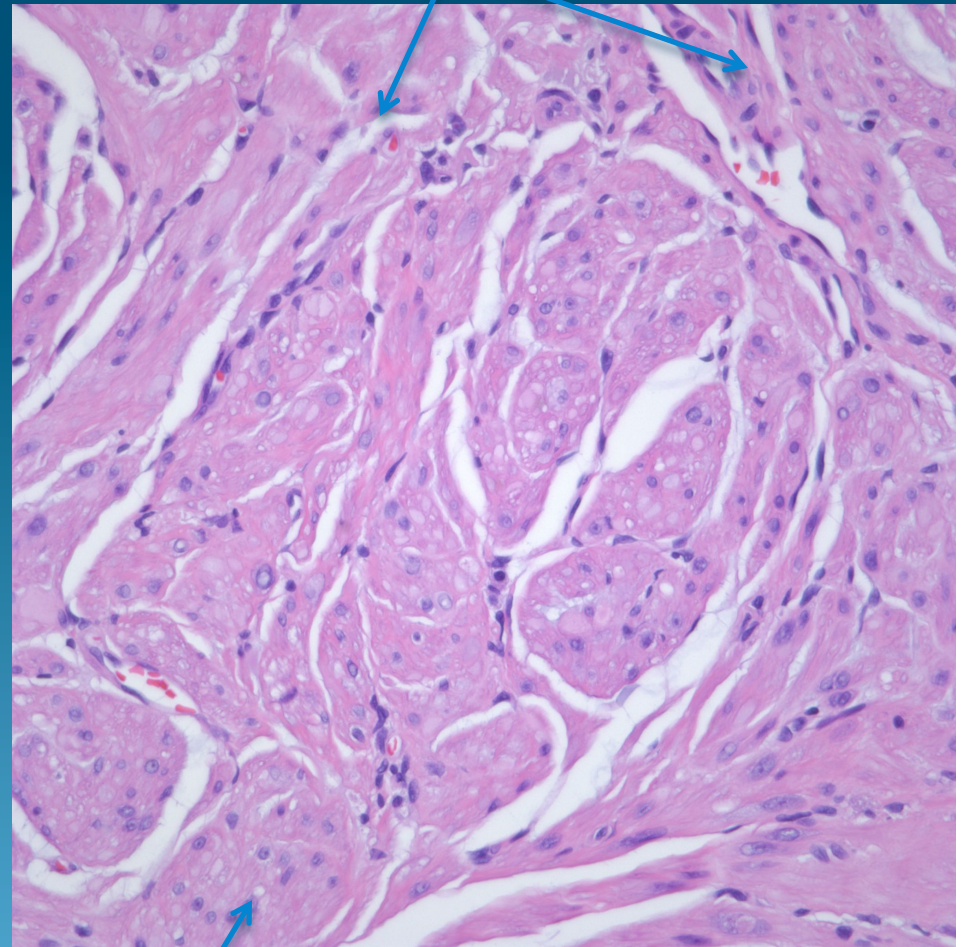

Cytoplasmic clearing around nuclei





Smooth Muscle Actin-Negative in collagenoma, positive in leiomyoma

